

APPROVED	FIG. 1
CLASS	SUBCLASS
DRAFTSMAN	435 7 83

Best Available Copy

6667156

667240 "FE096250

# Normal Brain

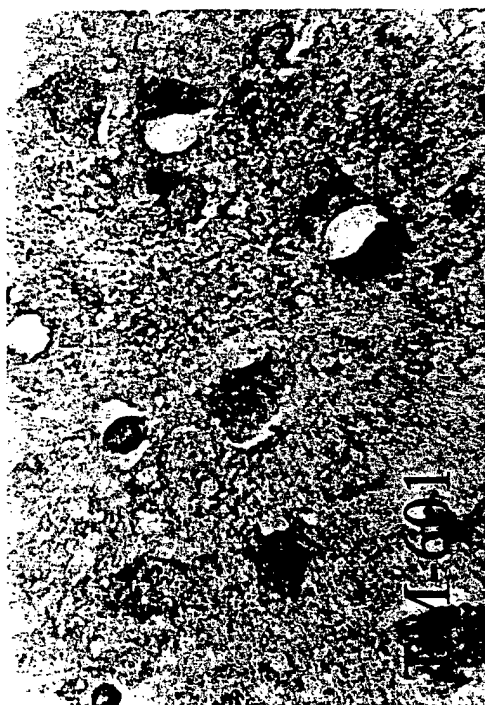

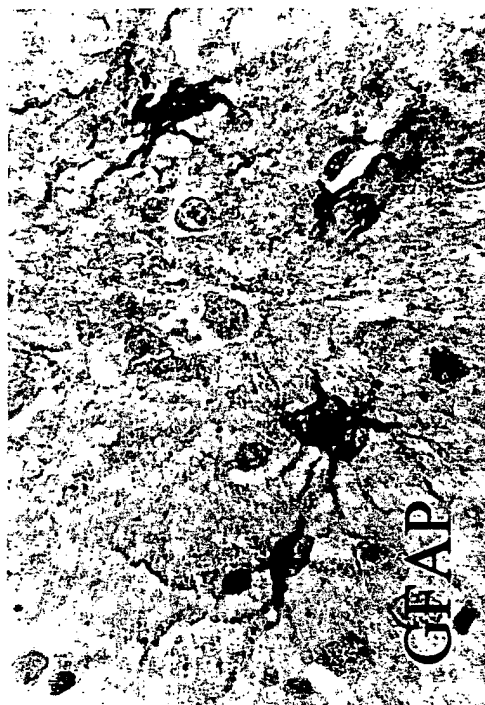

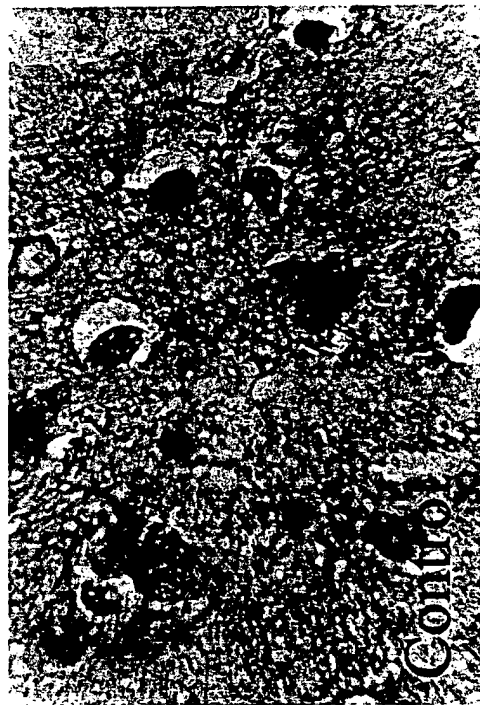

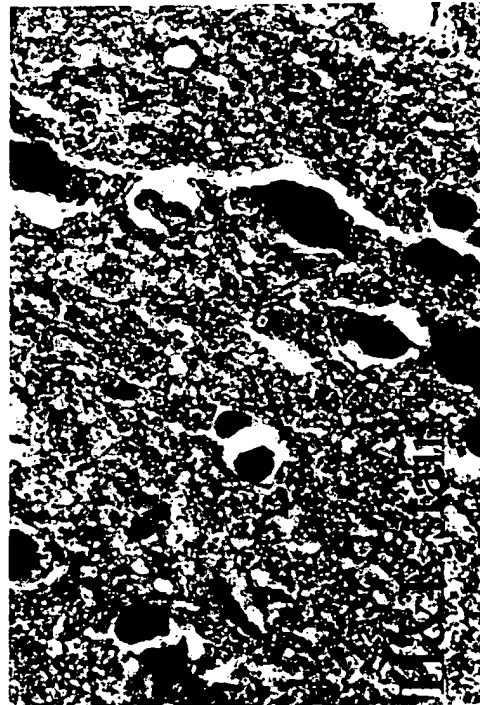

FIGURE 1

TM-601 Specific Binding to PNET tumors  
S.A. Lyons and H.W. Sontheimer

*Lyons*

66T240" FE096260

APPROVED	O.G. FIG.	
BY	CLASS	SUBCLASS
DRAFTSMAN		

## Glioblastoma multiforme



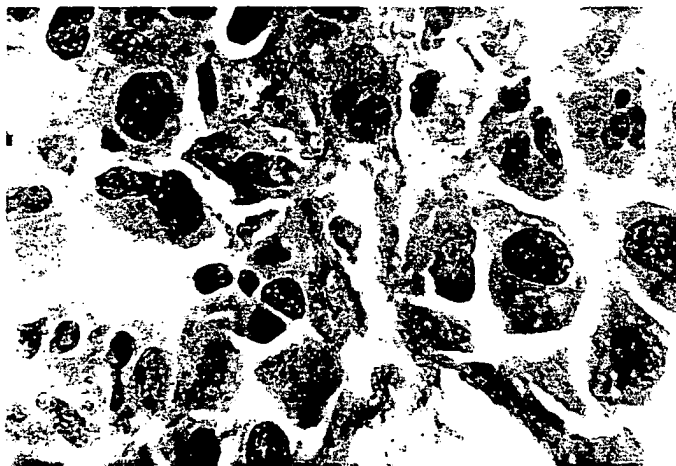

TM-601



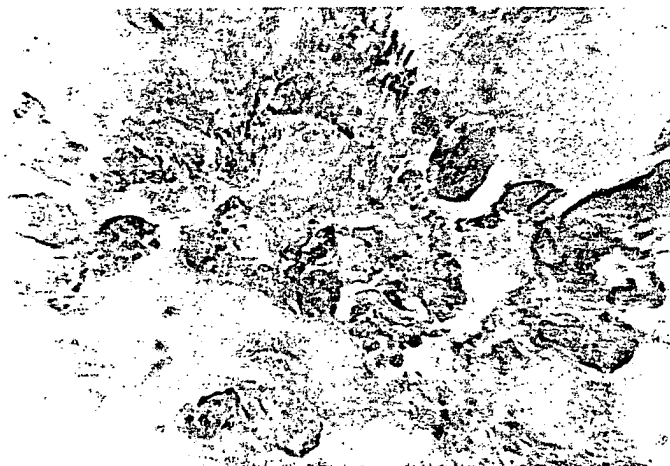

Control



H&E stain

FIGURE 2

TM-601 Specific Binding to PNF/T tumors  
S.A. Lyons and H.W. Sontheimer

66T240" T8096260

APPROVED	U.S. FIG.	
BY	CLASS	SUBCLASS
DRAFTSMAN		

## Adrenal Mass Neuroblastoma



H&E stain

Control

TM-601

FIGURE 3

TM-601 Specific Binding to PNET tumors  
S.A. Lyons and H.W. Sonthmeier

66F240"TE096260

APPROVED	FIG.
BY	CLASS / SUBCLASS
DRAFTSMAN	

## Pheochromocytoma



TM-601



Control



H&E stain

FIGURE 4

TM-601 Specific Binding to PNET tumors  
S.A. Lyons and H.W. Sontheimer

66T240" TE096260

APPROVED	D.O. FIG.	
BY	CH 13	SUBCLASS
DRAFTSMAN		

Normal Adrenal



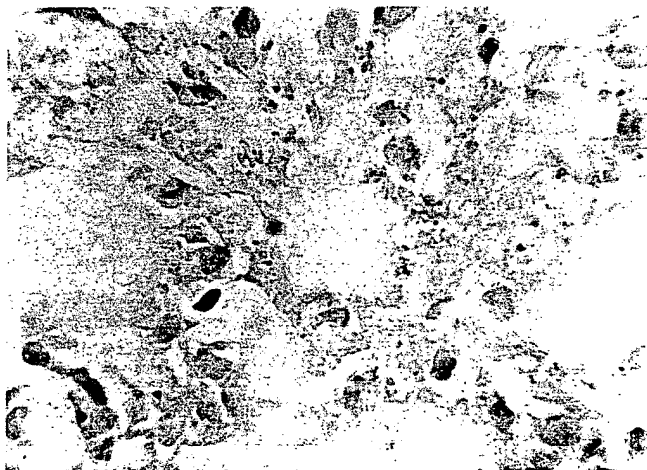

TM-601



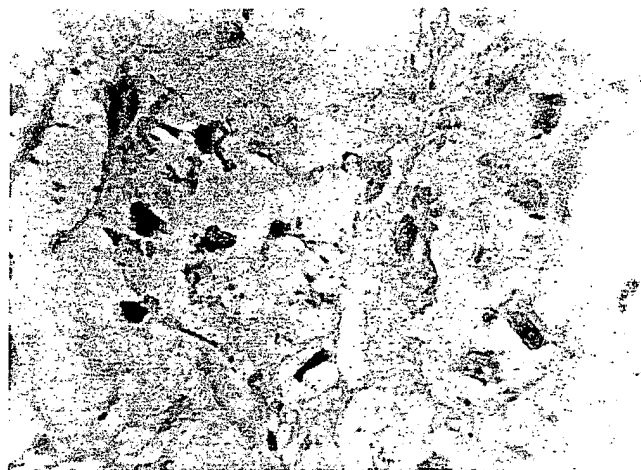

Control



H&E stain

FIGURE 5

TM-601 Specific Binding to PNET tumors  
S.A. Lyons and H.W. Sonthheimer

657240" FE096260

APPROVED	0.0. FIG.	
BY	CLASS	SUBCLASS
DRAFTSMAN		

# Melanoma to Brain



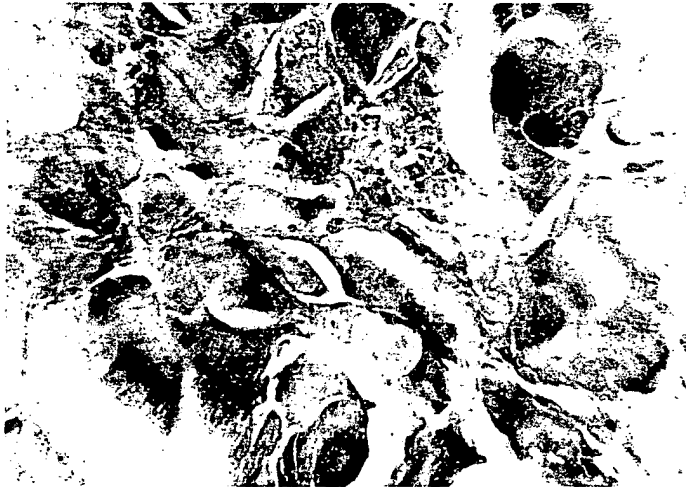

TM-601



Control



H&E stain

FIGURE 6

TM-601 Specific Binding to PNET Tumors  
S.A. Lyons and H.W. Sonthheimer

66T240" TEO96260

APPROVED	O.B. FIG.
BY	CLASS SUBCLASS
DRAFTSMAN	

# Melanoma to Lung



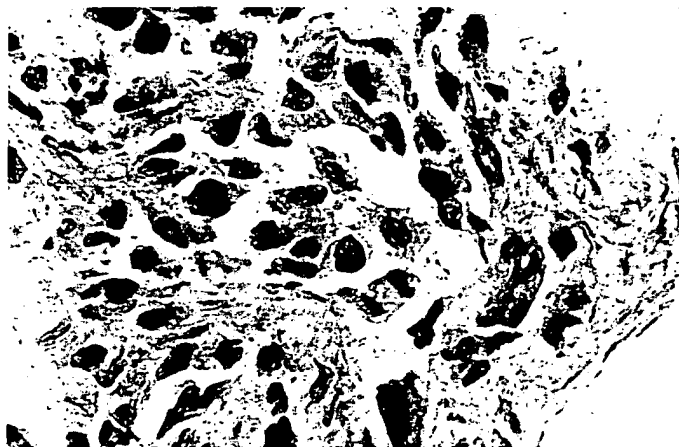

TM-601



Control



H&E stain

FIGURE 7

TM-601 Specific Binding to PNEI Tumors  
S.A. Lyons and H.W. Sonthheimer

651240" FE096260

APPROVED	O.G. FIG.
BY	CLASS SUBCLASS
DRAFTSMAN	

## Normal Breast Skin



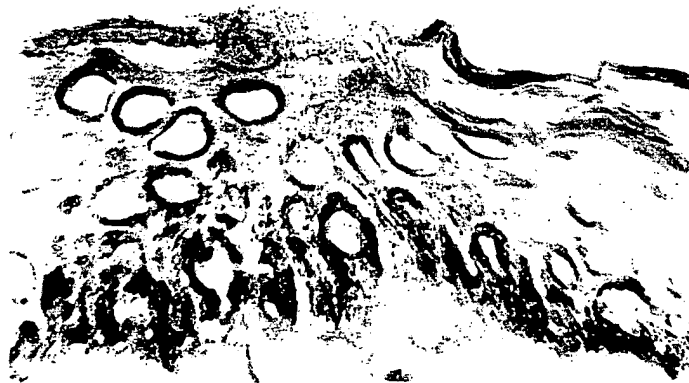

TM-601



Control



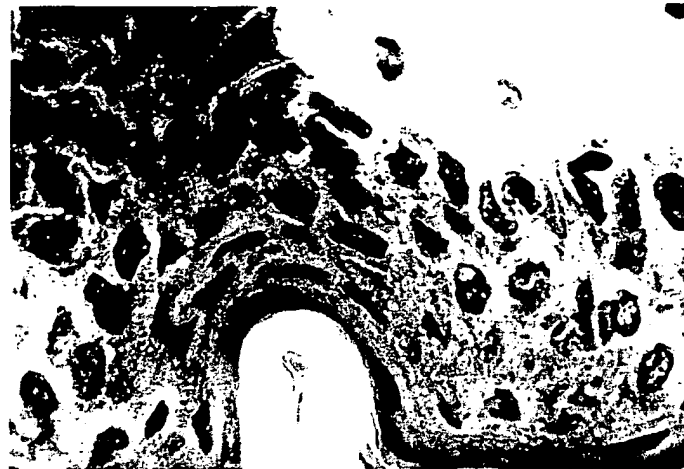

H&E stain

FIGURE 8

TM-601 Specific Binding to PNET tumors  
S.A. Lyons and H.W. Sonthelmer



66T240" FE096260

APPROVED	0.1. FIG.	
BY	CLASS	SUBCLASS
DRAFTSMAN		

## Small Cell Lung Carcinoma



TM-601



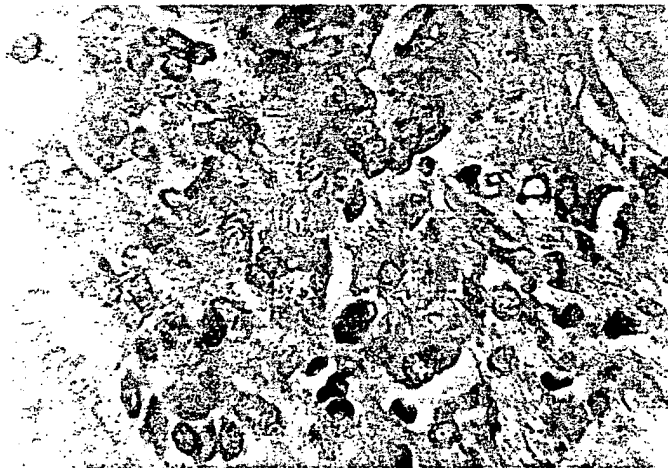

Control



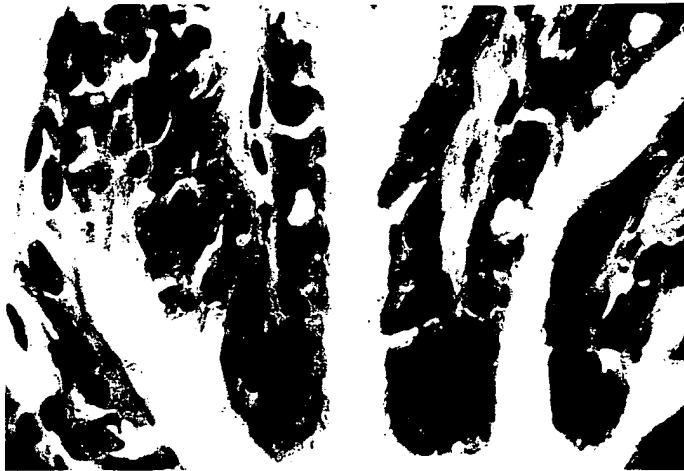

H&E stain

FIGURE 9

TM-601 Specific Binding to PNET tumors  
S.A. Lyons and H.W. Sonthmeier

66T240" FE096260

APPROVED	O.G. FIG.	
BY	CLASS	SUBCLASS
DRAFTSMAN		

Normal Lung



TM-601

Control



H&E stain

FIGURE 10

TM-601 Specific Binding to PNET Tumors  
S.A. Lyons and H.W. Sonthmeier

667240" FEB 96 260

APPROVED	O.G. FIG.	
LY	CLASS	SUBCLASS
DRAFTSMAN		

# Medulloblastoma



TM-601



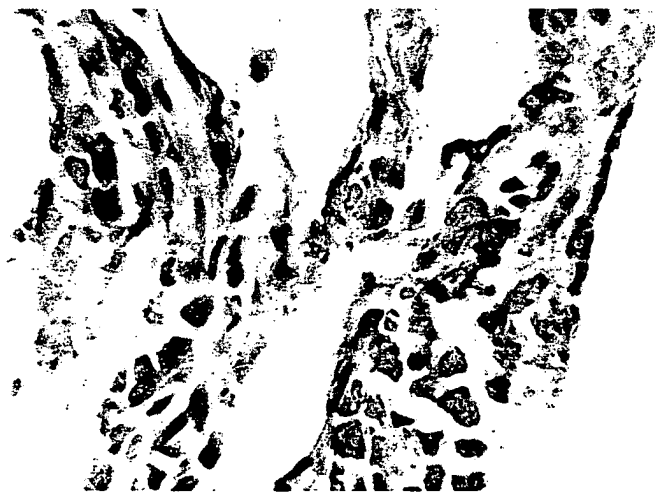

Control



H&E stain

FIGURE 11

TM-601 Specific Binding to PNET tumors  
S.A. Lyons and H.W. Sontheimer

66F240"FE095260

APPROVED	C.D. FIG.	
BY	CLASS	SUBCLASS
DRAFTSMAN		

## Ewing's Sarcoma



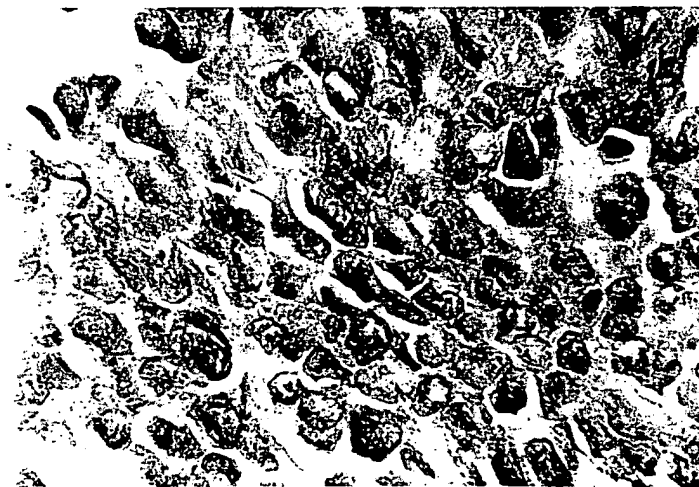

TM-601



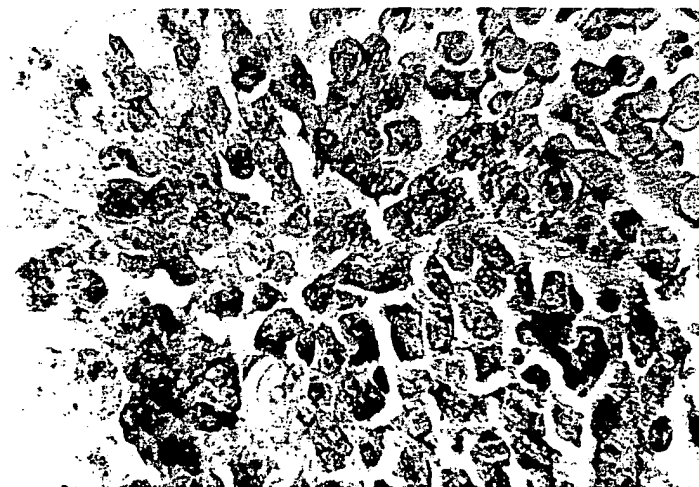

Control



H&E stain

FIGURE 12

TM-601 Specific Binding to PNET Tumors  
S.A. Lyons and H.W. Sontheimer

66F240"FE096260

APPROVED	D.B. FIG.	
BY	CLASS	SUBCLASS
DRAFTSMAN		

## Normal Stomach



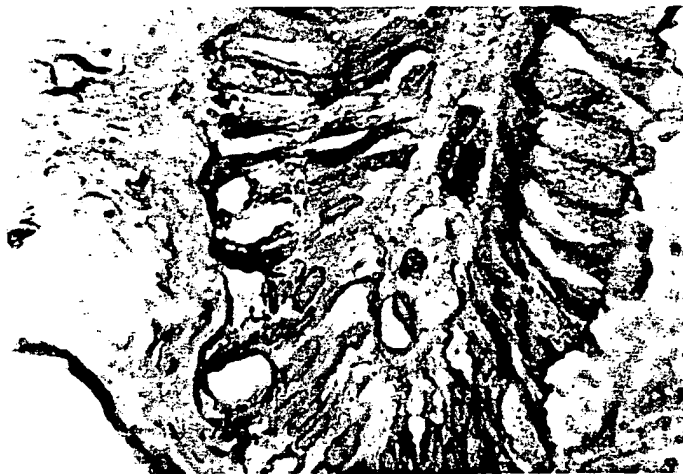

Control



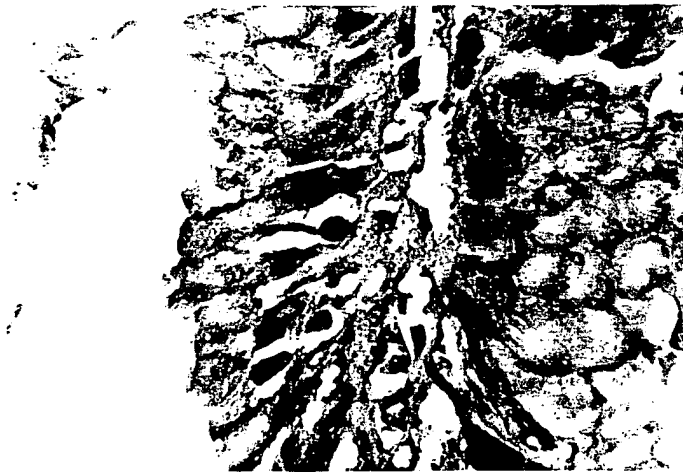

TM-601



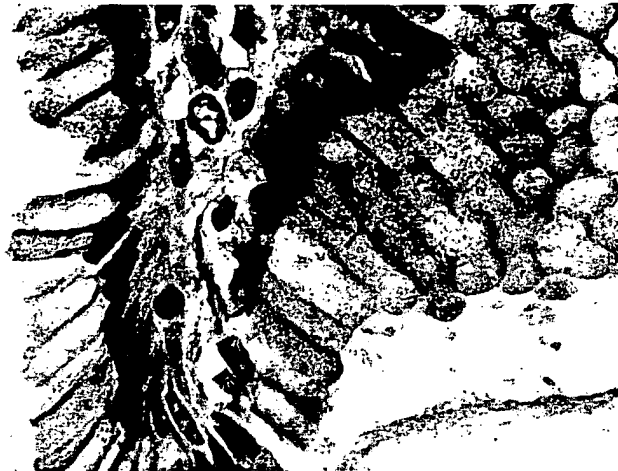

H&E stain

FIGURE 13

TM-601 Specific Binding to PNET Tumors  
S.A. Lyons and H.W. Sontheimer

66T240" TEO96260

APPROVED	ONE FIG.	
BY	CLASS	SUBCLASS
DRAFTS		

Normal Liver



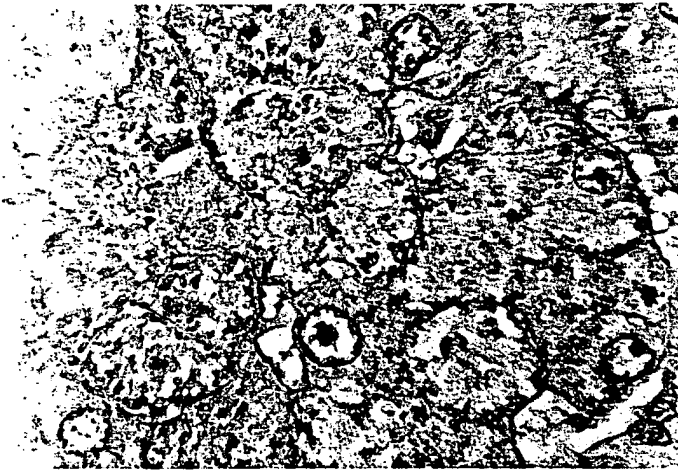

TM-601



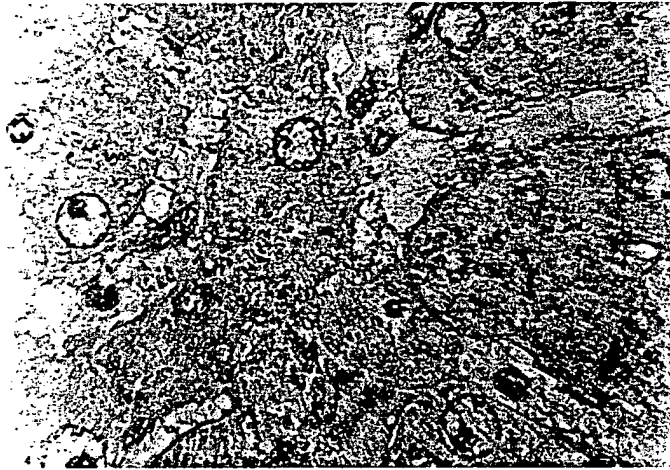

Control



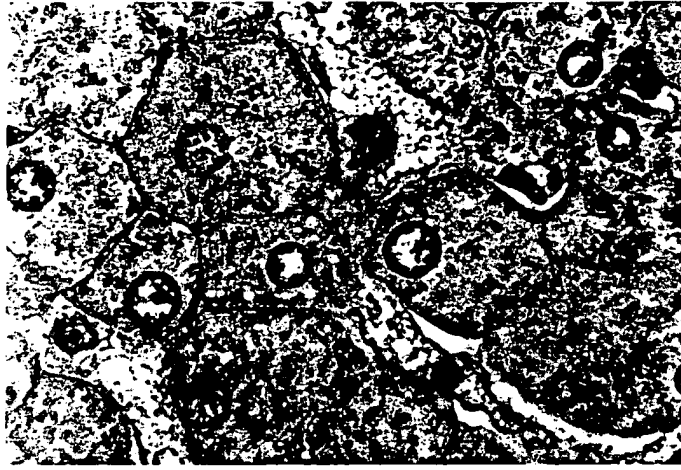

H&E stain

FIGURE 14

TM-601 Specific Binding to PNF/Tumors  
S.A. Lyons and H.W. Sonthelmer

66T240" FE096260

APPROVED	FIG.	
BY	CLASS	SUBCLASS
DRAFTSMAN		

Normal Spleen



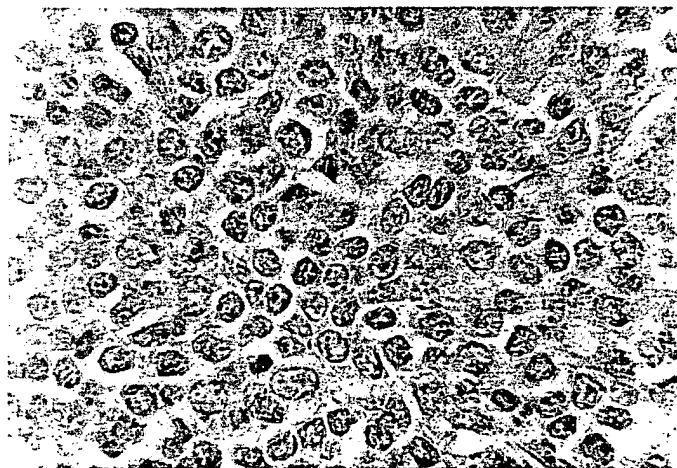

TM-601



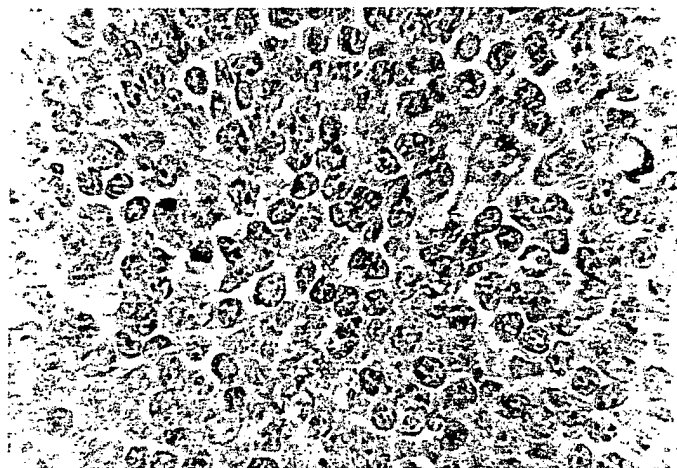

Control



H&E stain

FIGURE 15

TM-601 Specific Binding to PNEI tumors  
S.A. Lyons and H.W. Sonthelmer